Practical Guide to Medical Image Identification





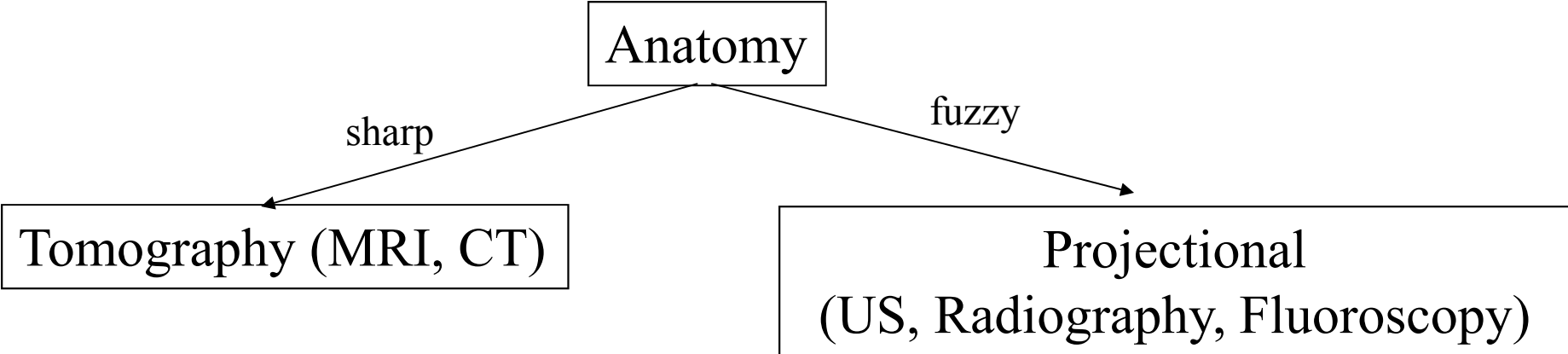

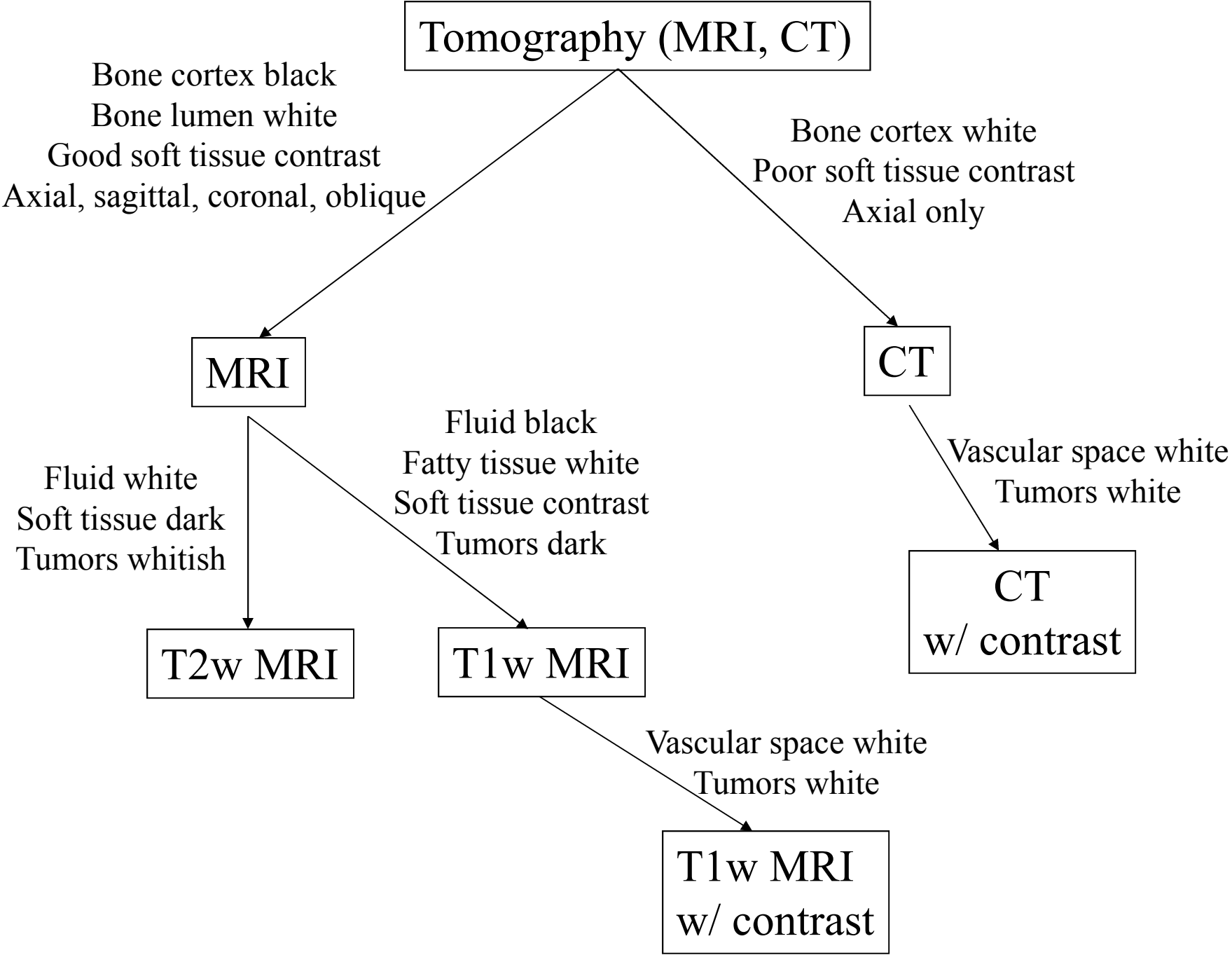

Projectional
(US, Radiography, Fluoroscopy)

Noisy
"Conical" format

US

Color

Doppler
US

Bones white

Radiography

Vascular space white
Tumors white

Radiography
w/ contrast

Bones black

Fluoro

Vascular space black
Tumors black

Fluoro
w/ contrast

Try it out on the following images

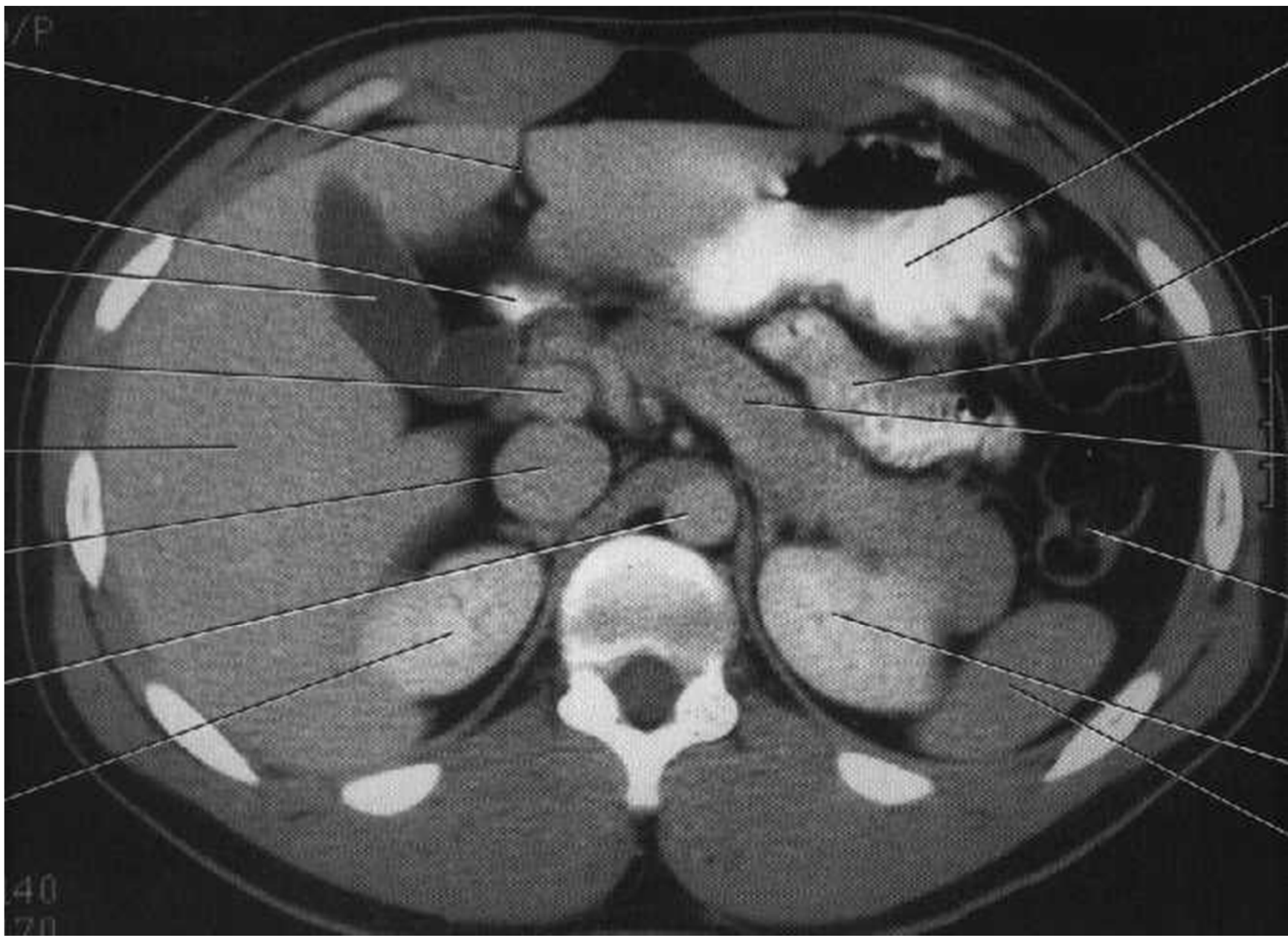

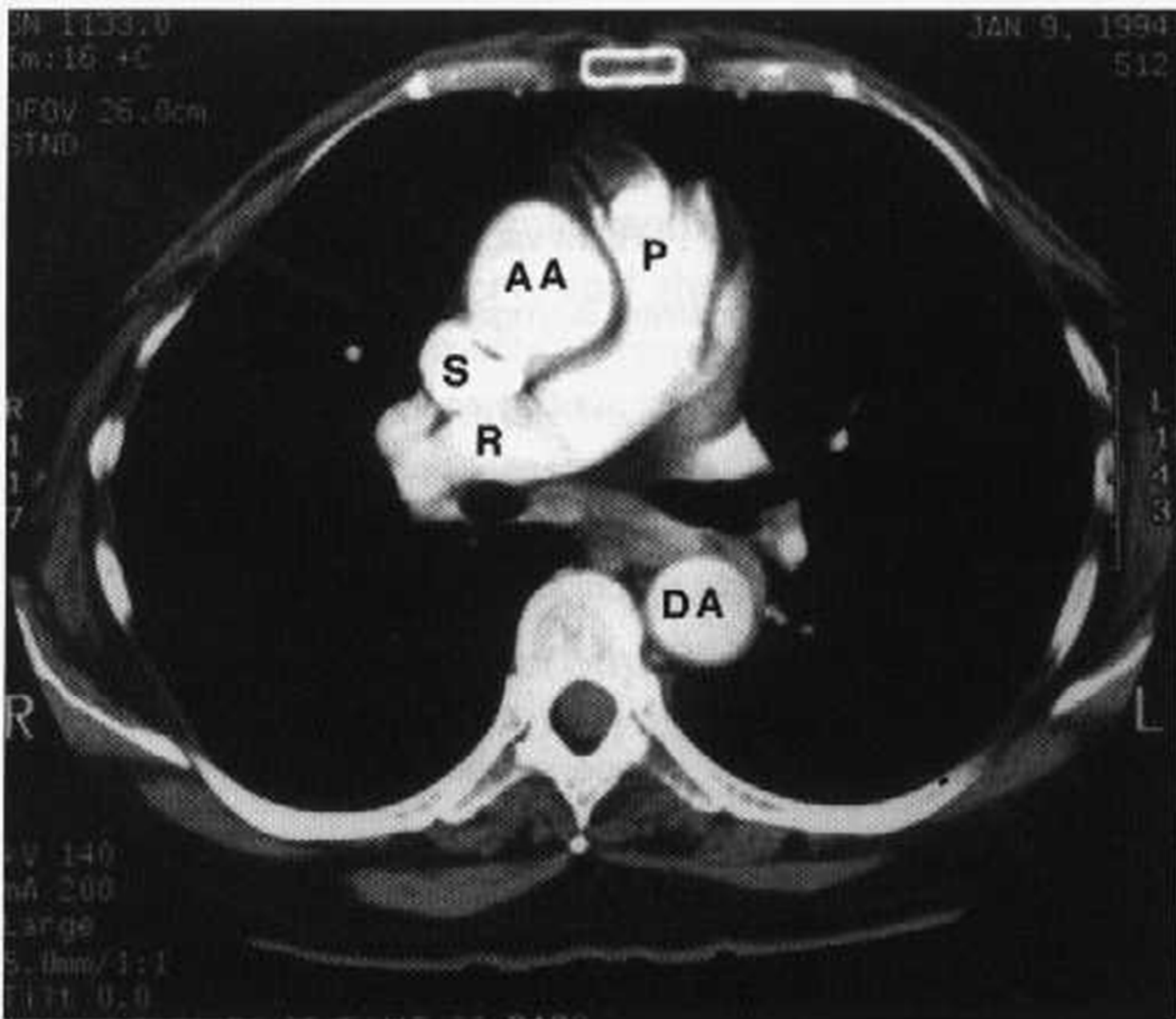

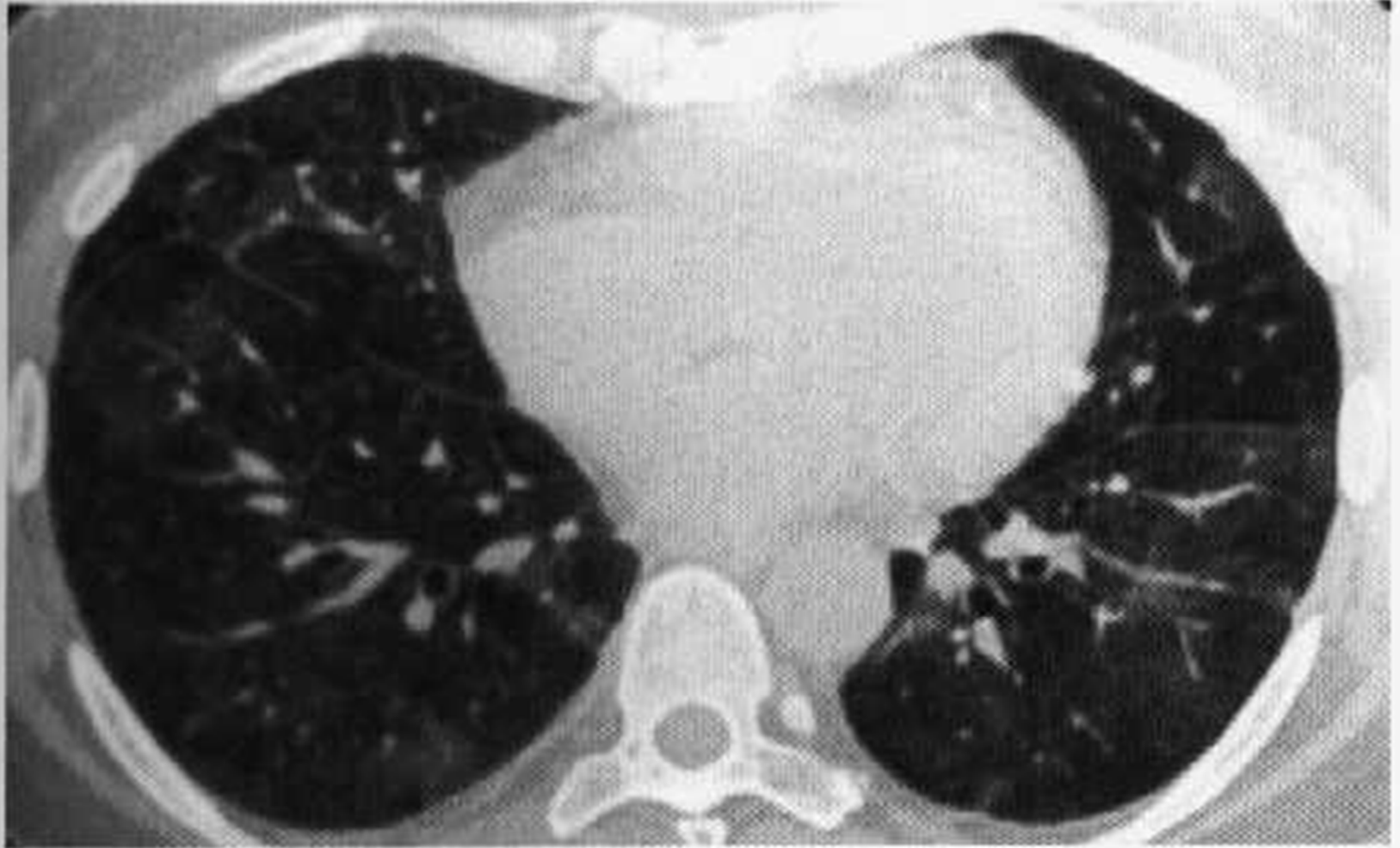

B











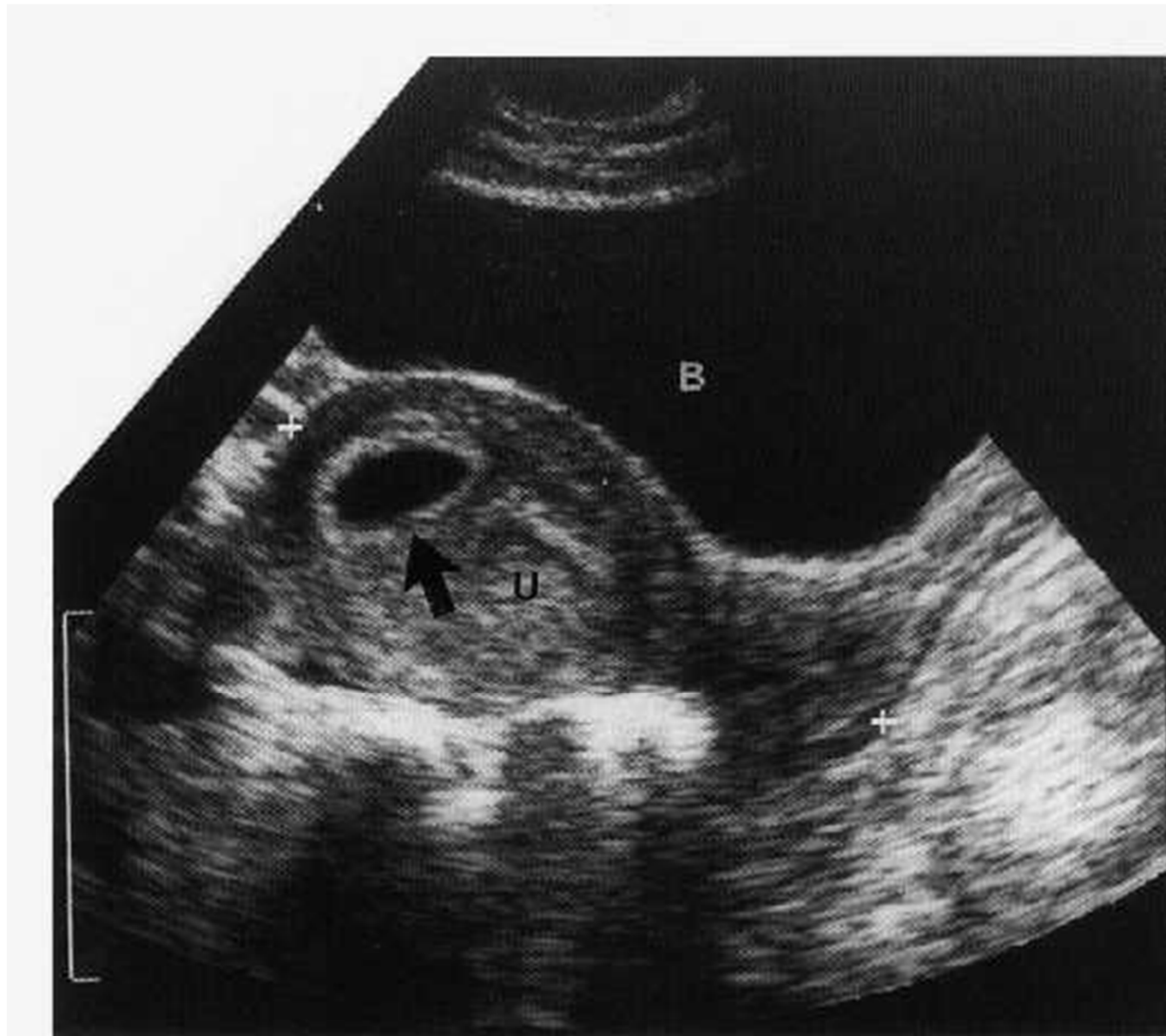

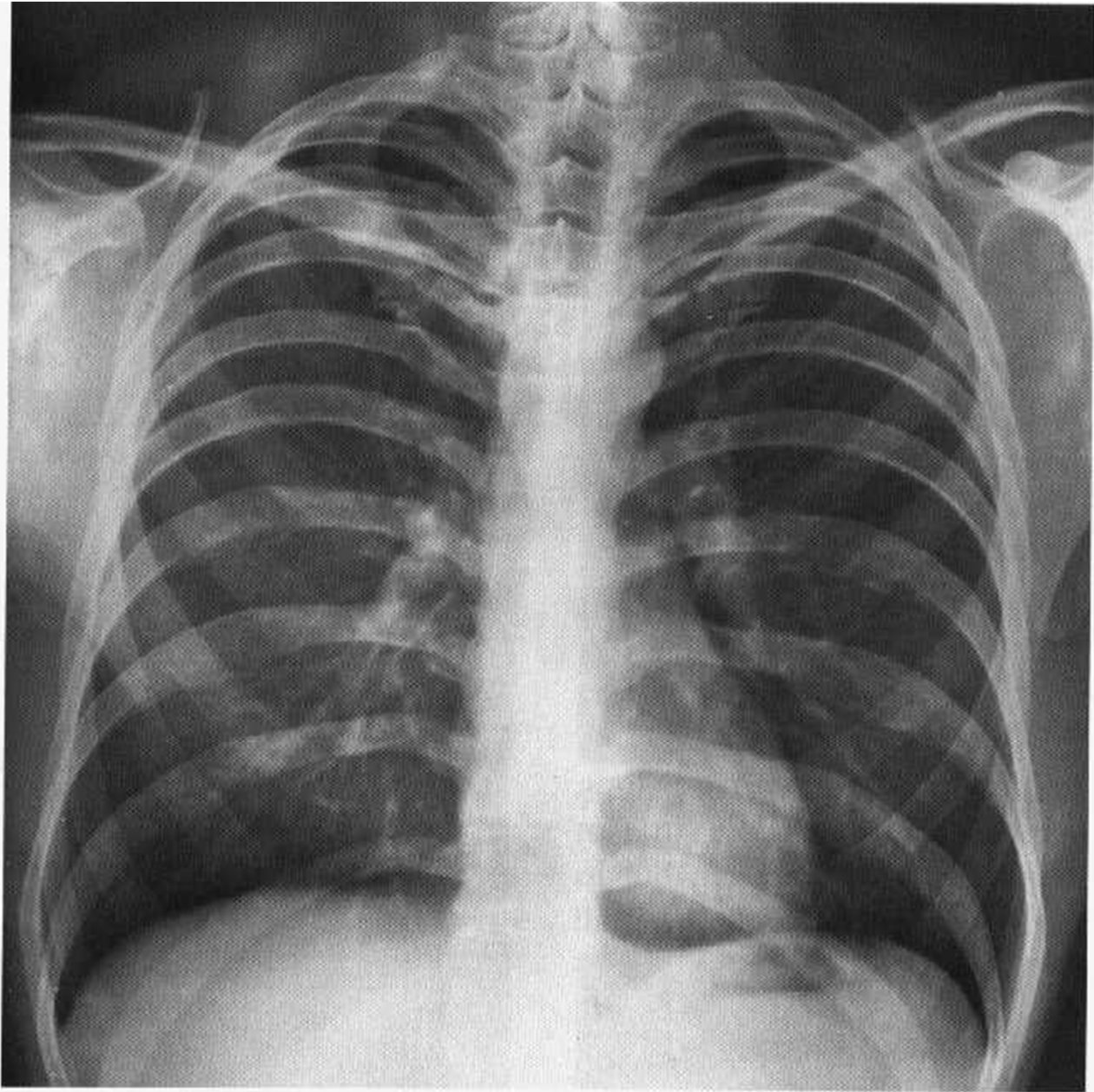

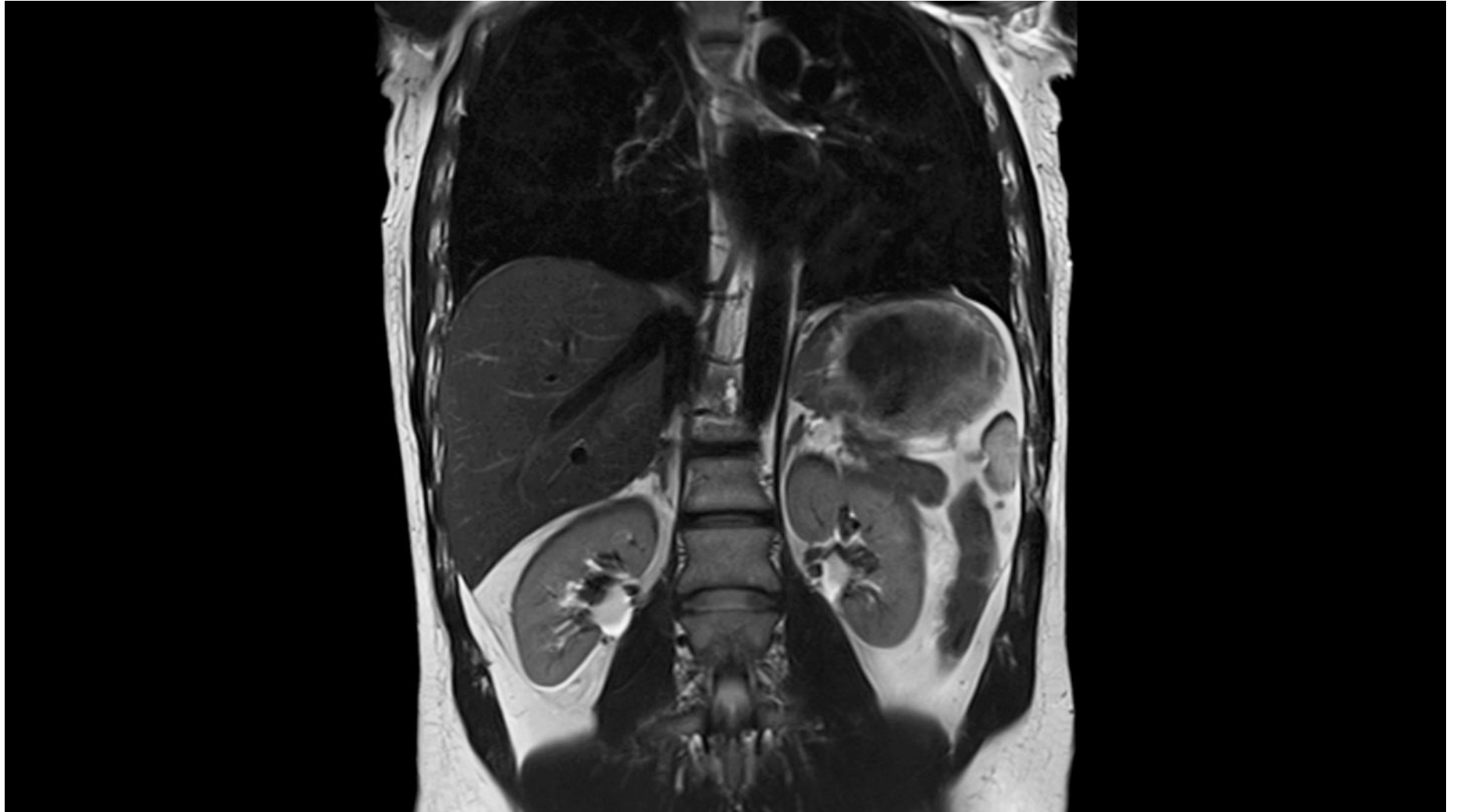

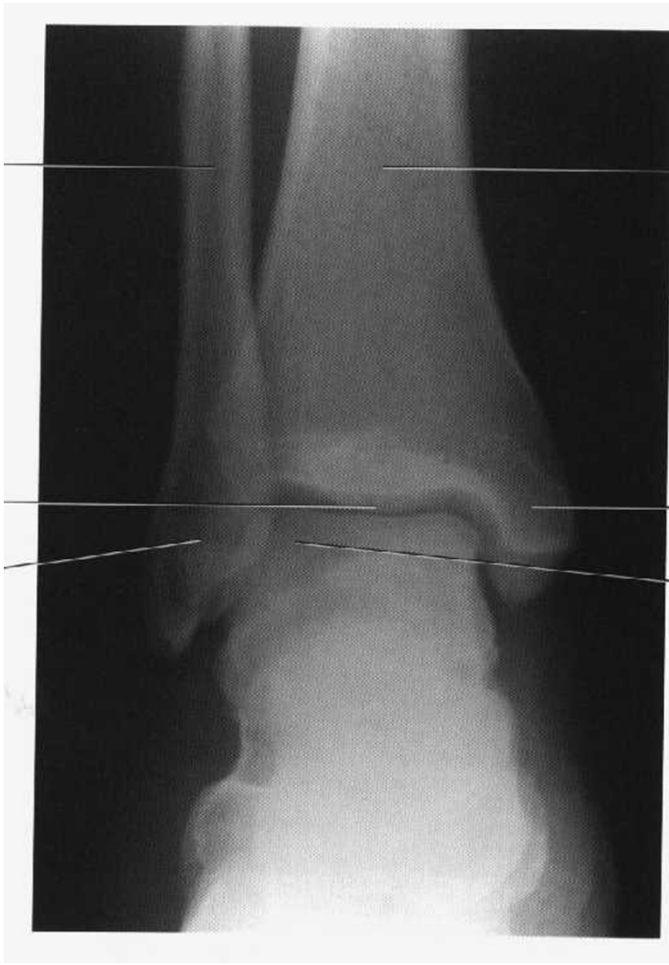

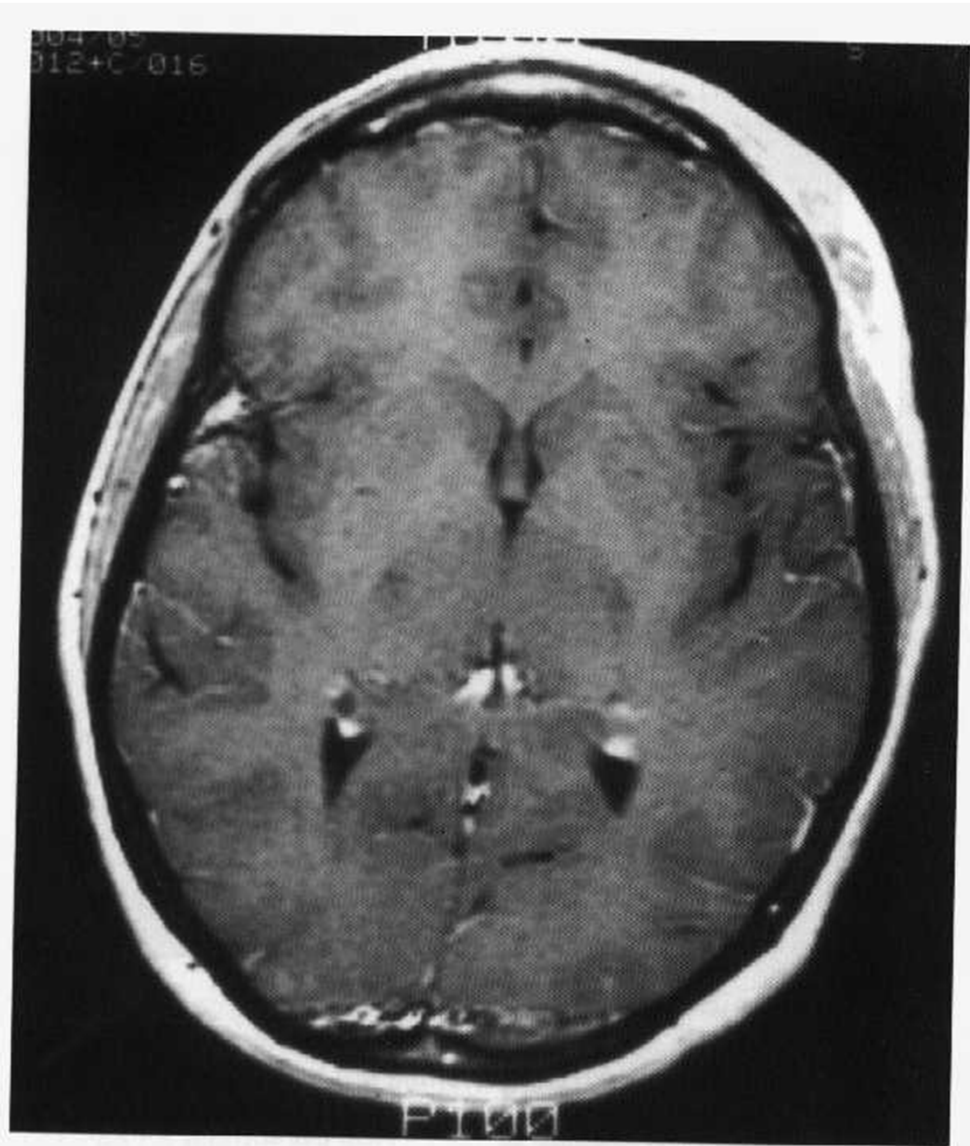

A

A

